

Name: Mr. Selladurai (MR. NO 1585658)

Age / Sex: 32 / M

Chief Complaints: (BE) Defective vision

Vision:

(RE) 6/24 $\xrightarrow{DH}$ 6/18
(LE) 6/36 $\xrightarrow{DH}$ 6/12P

DMxHypertension
on OHA, Insulin

NCT: $\begin{matrix} & 13 \\ & \swarrow \\ 18 & \end{matrix}$

Anterior Segment:

	(RE)	(LE)
Pupil	Sluggish	Sluggish
Conjunctiva	(N)	(N)
Cornua	Clear	Clear
Ac	(N)	(N)
Iris	NCP	NCP
Lens	2mm Clear	2mm Clear



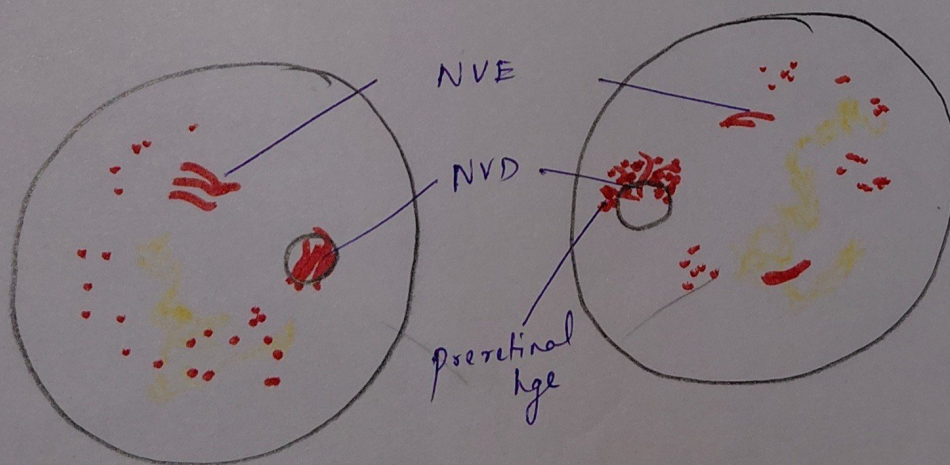

Diagnosis:

(BE) PDR

Plan :

(BE) PRP

(LE) Inj Avastin

Name: Mr. Kamraj

Age/Sex: 47/M

Chief Complaints: (LE) Defective vision - 10 days.

Vision: $\begin{cases} 6/9 \xrightarrow{\text{TPH}} 6/6P \\ 6/18P \xrightarrow{\text{CPH}} 6/12P \end{cases}$

NCT: $\begin{cases} 18 \\ 20 \end{cases} \quad \text{C/T} \begin{cases} 60/ \\ 625 \end{cases}$

Anterior Segment:

DM - 4 yrs, HTN - 20 days
(RE) IOL Ex - 1.5 yrs.

(RE)

(LE)

Lids

(N)

(N)

Conjunctiva

(N)

(N)

Cornea

(N)

(N)

Ac

(N)

(N)

Sclera

(N)

(N)

Iris

(N)

(N)

Lens.

PCIOL

NS-3.

Pupil.

Sluggish
RTL.

Sluggish RTL.

Diagnosis:

(BE) PDR
(RE) Pseudophakia
(LE) Senile cataract



PRP
2 sitting given



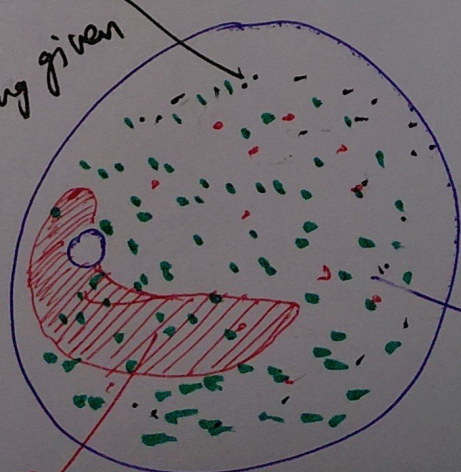

VH
Hazy
media

PRH

NVE

NAME Mr. BALRAJ (MR NO - 1585146)

AGE/SEX 54Y / Male

CHIEF COMPLAINTS Defective vision - (LE) - 20 days
HTN - 1 month

VISION — 6/9 PEPH 6/6
— 6/12 CEPH 6/6

NCT — 11 mmHg
— 10 mmHg

ANTERIOR SEGMENT

	R	L
CONJUNCTIVA	Normal	Normal
CORNEA	clear	clear
AC	N	N
IRIS	NCP	NCP
PUPIL	3mm RTL	3mm RTL
LENS	Clear NS-2	Clear NS-2

POSTERIOR SEGMENT



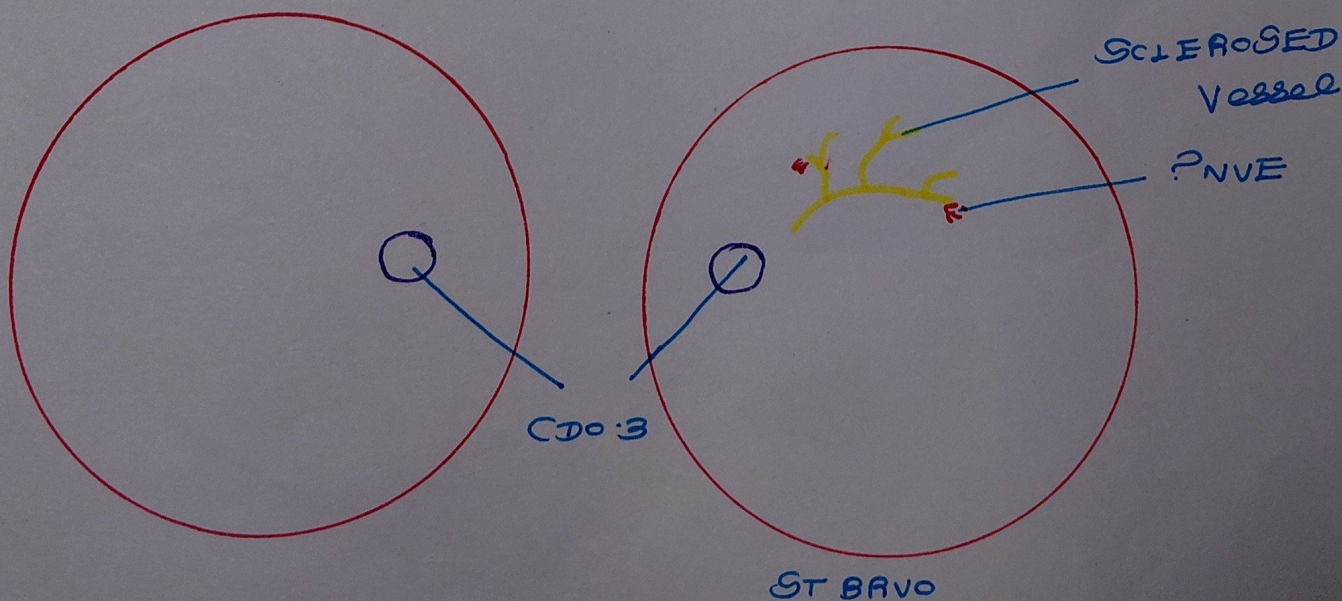

DIAGNOSIS

BE - Senile
cataract

BE - old
ST BAVO

PLAN

LE Sectoral PAP

DVR — $-1.00D$ cyl 100° 6/6

— $-1.50D$ cyl 60° 6/6

NVR — N12 } $\bar{C} + 2.25D$ sph
— N12 } $\bar{N}_6$

NAME Mrs. RAJATHI 78 (1585210 MANO)

AGE/SEX 78y / Female

CHIEF COMPLAINTS - Defective Vision LE - 4 days DM HTN } - 2y

VISION - RE - 6/18 EPH 6/12

- LE - CF at 50

PCIOL - 18y

NCT - 14 mmHg

- 17 mmHg

ANTERIOR SEGMENT

EYELIDS

(A)

Normal

(L)

Normal

CONJUNCTIVA

Normal

Normal

CORNEA

Clear

Clear

AC

N depth

N depth

IRIS

NCP

NCP

PUPIL

3mm

3mm

ATL

ATL

LENS

PCIOL

PCIOL

POSTERIOR SEGMENT



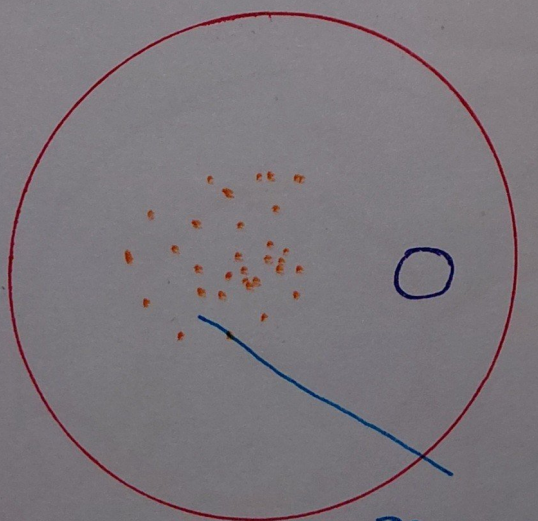

DRAUSEN



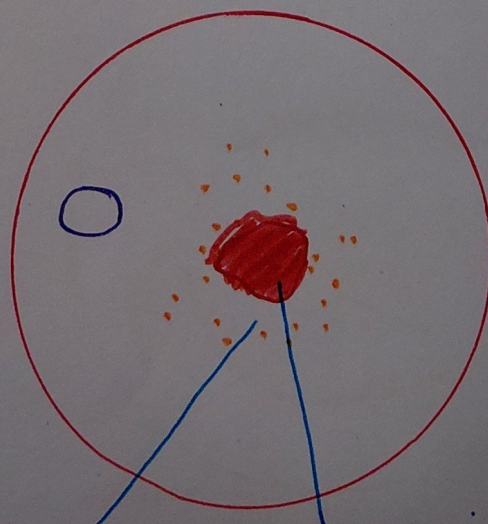

DRAUSEN

Sub retinal Hemorrhage

DIAGNOSIS

BE - Age related macular
Degeneration

BE - PCIOL

PLAN

LE 3 doses of Avastin
injection

BE IOL Sx done in JEH, Ariyalur
134 back

LE Defective vision - 1 week back

Name : Ms. Alphonsa Mary G (MR. No. 1388988)

Age/Sex : 66/F

Chief Complaints : RE Defective Vision - 24
(LE) Defective vision - 44

NIR
Comorbs

Vision :

(RE) : 6/60 $\xrightarrow{\text{CPH}}$ 6/36 P

(LE) : 3/60

(LE) - 3 doses of Inj Avastin given

NCT — 15
— 17

(BE) V OCT / Disciform scar.
(31/3/25) Foreal atrophy

Anterior Segment :

	(RE)	(LE)
Conjunctiva	(N)	(N)
Cornea	Clear	Clear
Iris	NCP	NCP
AC	(N)	(N)
Lens	ACC, NI-2	ACC, NS-2

Fundus :



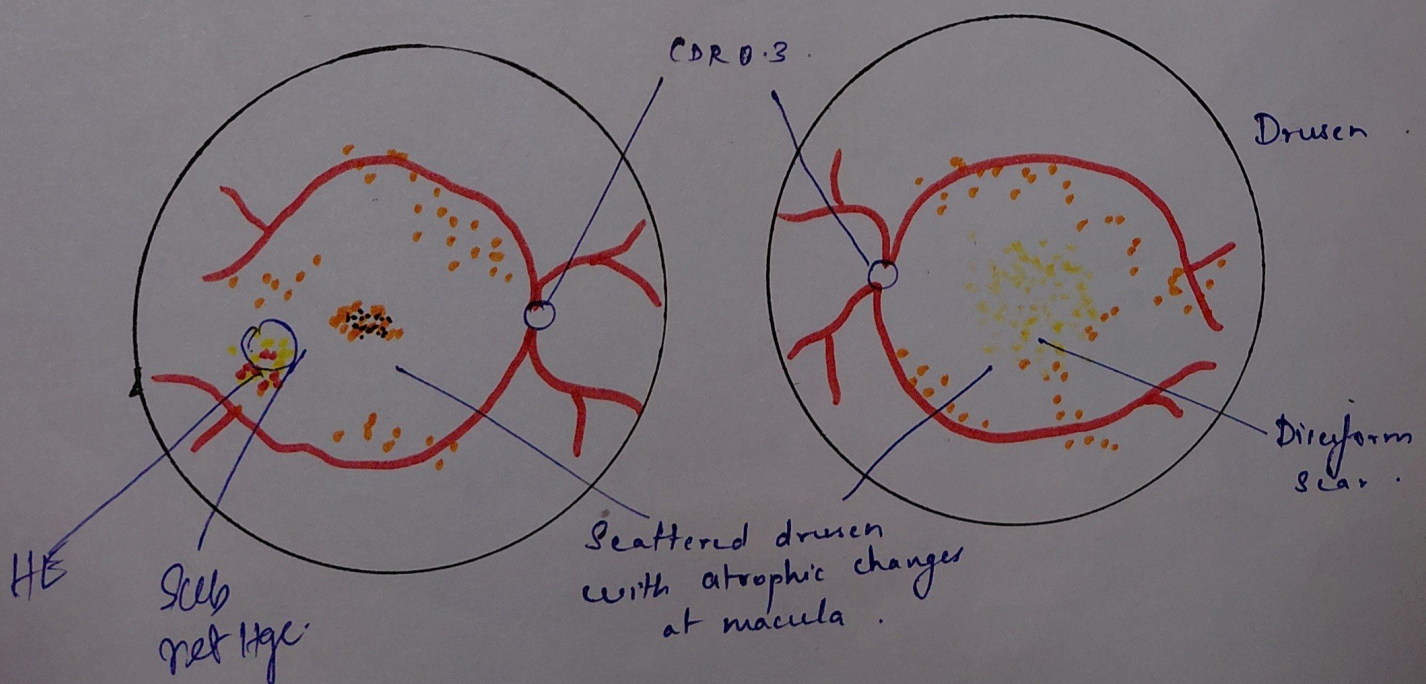

NAME Mrs AKILAMBAL (BARNO - 1584220)
AGE / SEX 61y / Female

Diagnosis:

(BE) Age related macular degeneration
(BE) Senile Cataract

NAME Mrs AKILAMBAL (MARNO - 1594220)

AGE / SEX 61y / Female

CHIEF COMPLAINTS BE Defective Vision - 2y

DM - 10y

HTN - 10y

VISION — 6/36 CPH 6/18
— 6/18P CPH 6/9

NCT — 14 mmHg
— 18 mmHg

ANTERIOR SEGMENT

CONJUNCTIVA

(A)

Pterygium

(L)

Normal

CORNEA

Clear

Clear

AC

N

N

IRIS

NCP

NCP

PUPIL

3mm

3mm

LENS

ATL

ATL

NS-2

NS-2

Cortical cataract

Cortical cataract

POSTERIOR SEGMENT



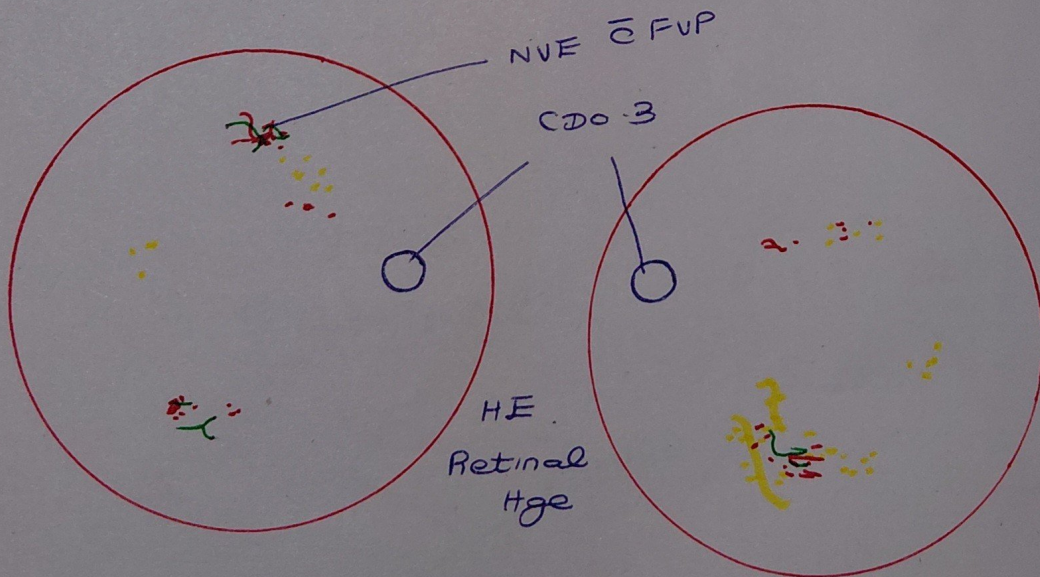

DIAGNOSIS

BE Senile cataract

BE Proliferative diabetic retinopathy

PLAN

BE PRP

NAME: Mrs. Sundharambal, 67/F (1585462)

V_n < 6/18P $\xrightarrow{TPH}$ 6/18P
 6/36 $\xrightarrow{TPH}$ 6/24P

ref < 12
 11

Anterior Segment:

Lids

Conjunctiva

Cornea

AC

Sclera

Iris

Lens

RE

(N)

Pinguecula

(N)

(N)

(N)

PxF

NS-3

PxF in ALC

LE

(N)

Pinguecula

(N)

(N)

(N)

PxF

NS-3

PxF in ALC

K/C/O

DM - 4 yrs

HTN - 4 yrs

CAD - 4 years

RE Defective

Vision - 4 months



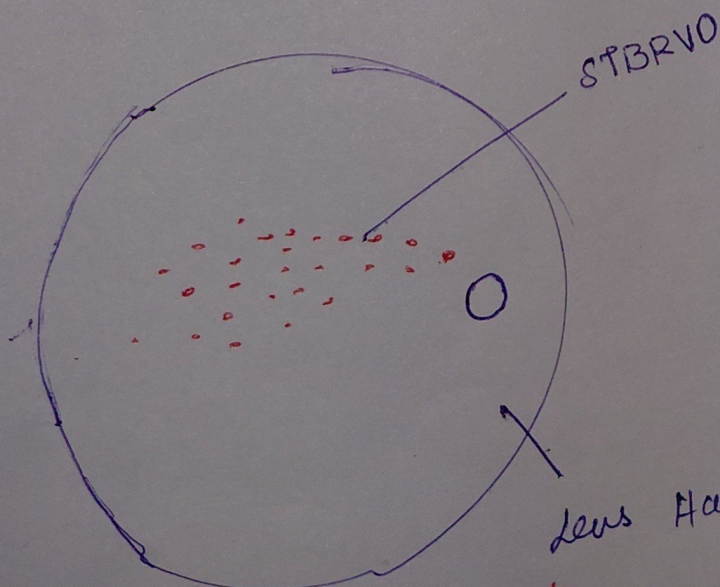

Diagnosis: (BE) Senile cataract
 (RE) STBRVO

Name: Mrs. Mary. Pappathi (MR. NO: 1064693)

Age/Sex: 49/F

Chief Complaints: (BE) Defective vision
Vision: Since childhood

(RE): 1/60

(LE): 3/60

H/o night blindness

K/O DM & HTN x 6 yrs

H/o younger

Sibling with RP

Non Consanguineous

NCT: — 15
— 19

Anterior Segment:

	(RE)	(LE)
Conjunctiva	(N)	(N)
Cornea	Clear	Clear
AC	(N)	(N)
Iris	NCP	NCP
Lens	NS-2	NS-2

Fundus:



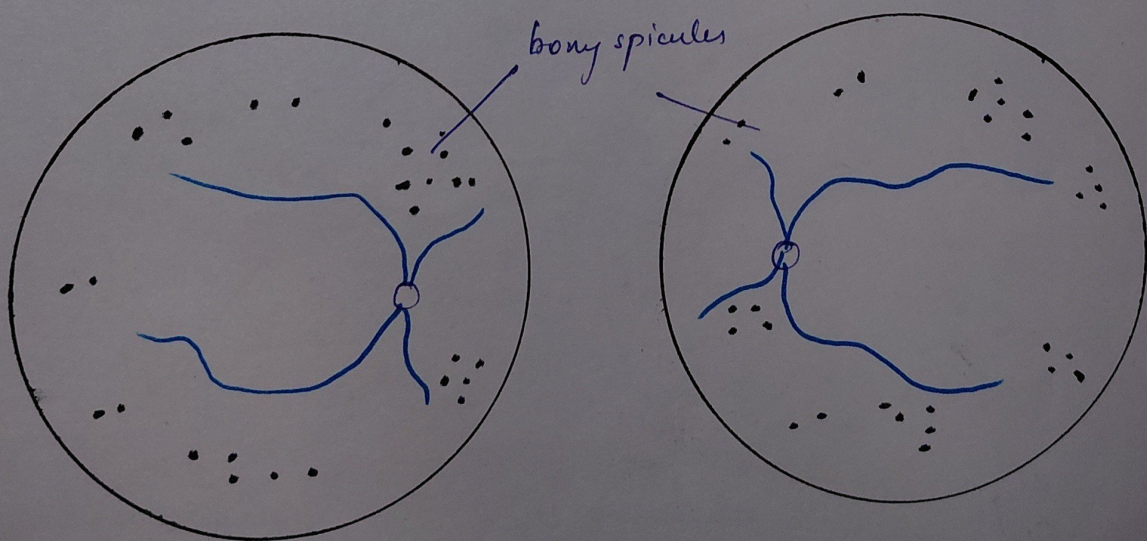

Diagnosis:

(BE) Retinitis Pigmentosa

(BE) Senile Cataract

NAME ARPUTHAMARY (MR NO - 1281611)

AGE/SEX 63Y / Female

COMPLAINTS Defective vision BE (night vision)

VISION RE 6/18 C PH 6/6P
LE 6/18 C PH 6/9P

NCT

— 15 mmHg

— 16 mmHg

— 0.75D sph / -0.50D cyl 90°
Dn — +1.50D cyl 160° - 6/9P

NVn — +2.50D } NG
— +2.50D }
N18

ANTERIOR SEGMENT

	RE	LE
PUPIL	3mm ATL	3mm ATL
CONJUNCTIVA	Pterygium	Normal
IRIS	NCP	NCP
CORNEA	Clear	Clear
AC	Normal	Normal
LENS	PCIOS	PCIOS

K/C / OHTN x 1 month
Consanguineous (Parents) marriage
↓
Children { Son
Daughter
↓
Both RP.

POSTERIOR SEGMENT



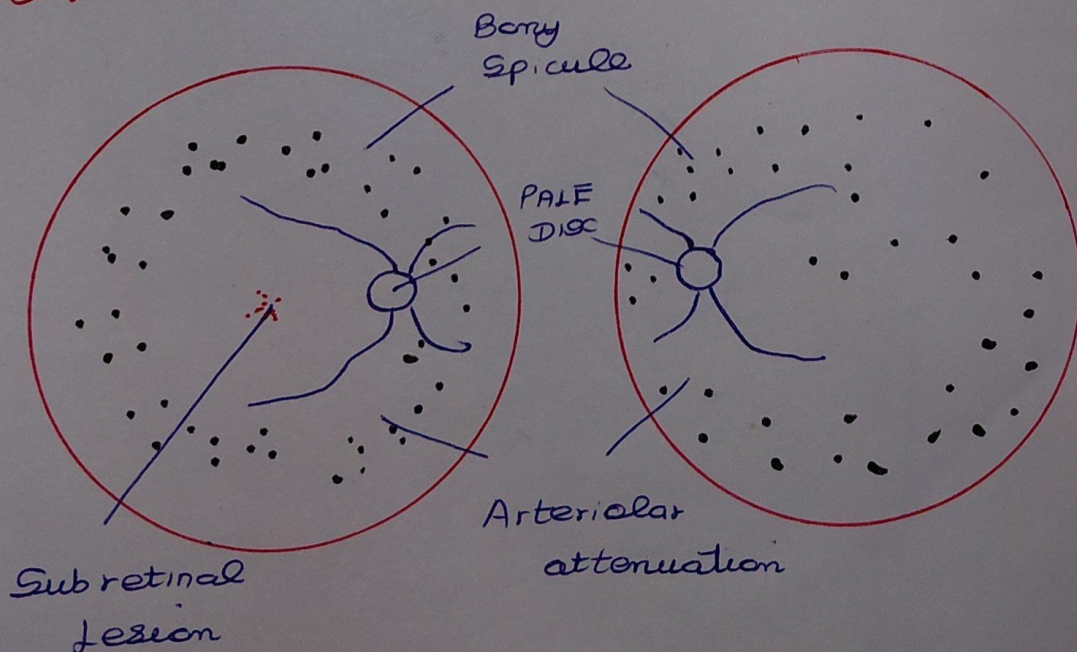

DIAGNOSIS

BE Pseudophakia
BE Retinitis Pigmentosa

BE macula OCT

— AE Subfoveal
Scar

— LE Subfoveal Scar

PAST SURGICAL HISTORY

BE IOL 1 year back

RE - Chennai Private

LE - Agarwal Trichy

FAMILY HISTORY

Both her children have RP

NAME Mrs PARAMESHWARI (MA No 1265283)

AGE/SEX 474/ Female

CHIEF COMPLAINTS Defective VISION - RE since childhood

VISION — RE - 1/60
— LE - 6/9

NCT — 19 mmHg
— 21 mmHg

AT

CCT

July - 2025
↓
10L Sx.

ANTERIOR SEGMENT

CONJUNCTIVA	Normal	Normal
CORNEA	Normal Microcornea	Clear Micro Cornea
AC	N depth	N depth
IRIS	Iris Coloboma	Iris Coloboma
PUPIL	Bm Key Hole Pupil	Key Hole Pupil
LENS	IMC CNS - 3D	PC IOL

POSTERIOR SEGMENT

(RE) Esotropia





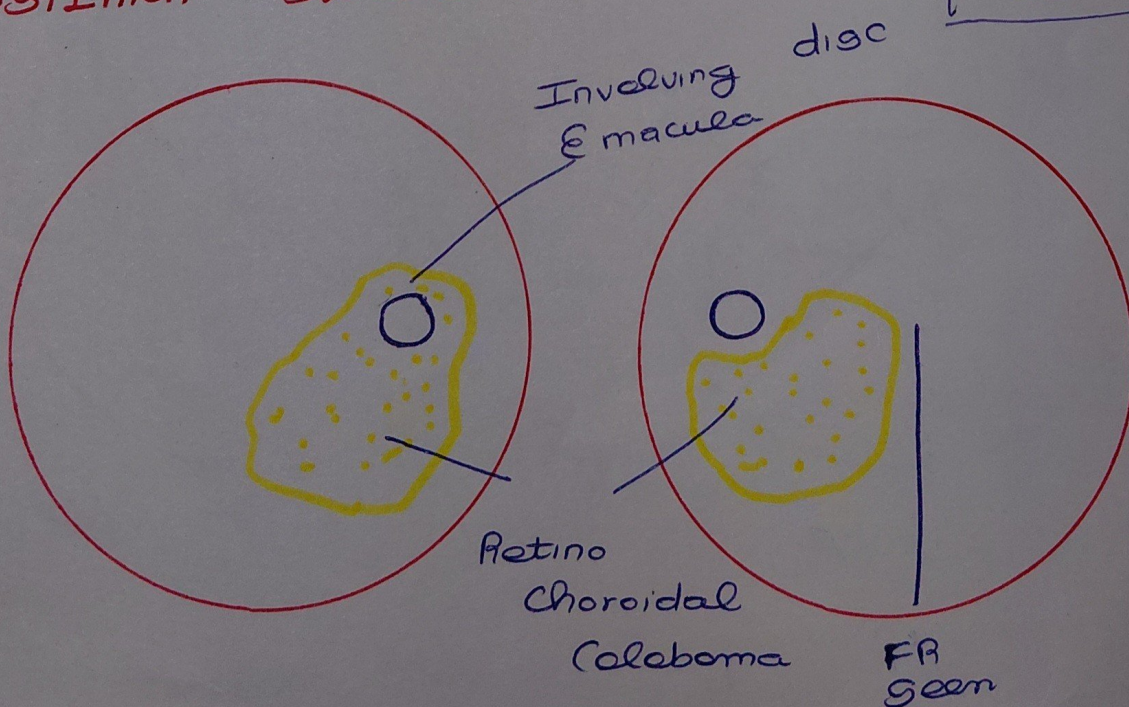

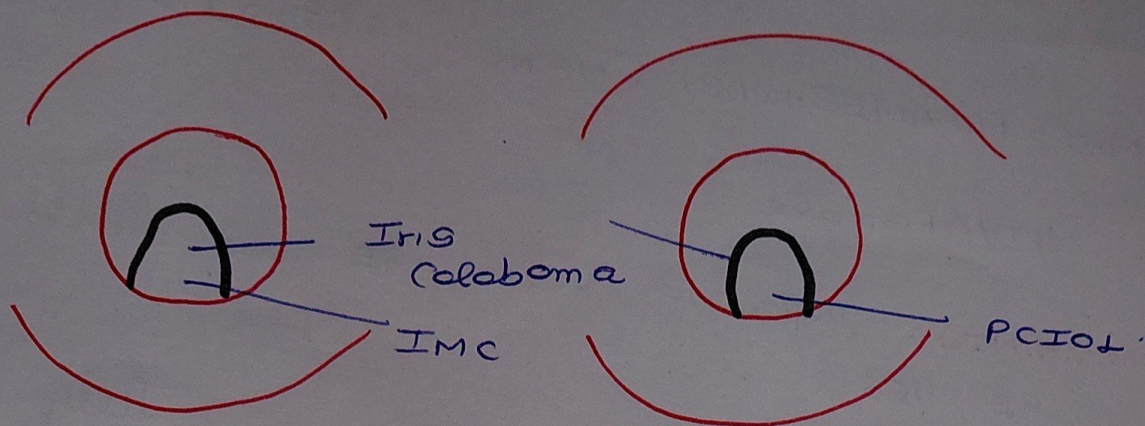

DIAGNOSIS

BE - Micro Cornea

BE Iris Coloboma

BE Retino choroidal
Coloboma

RE - Senile cataract

LE - Pseudophakia

LE IOL Surgery done in 28/07/25

Name : Mrs. Rasathy K (MR. NO: 154-3930)

Age / Sex : 34 / F

Chief Complaints : (BE) Defective vision

Vision :

(RE) 3/60 $\xrightarrow{PH}$ 6/60

(LE) 4/60 $\xrightarrow{PH}$ 5/60

Net : — 13
— 13

Anterior Segment :

Conjunctiva

Cornea

AC

Iris

Lens

(RE)

(N)

Clear

(N)

NCP

Clear

(LE)

(N)

Clear

(N)

NCP

Clear

Fundus :



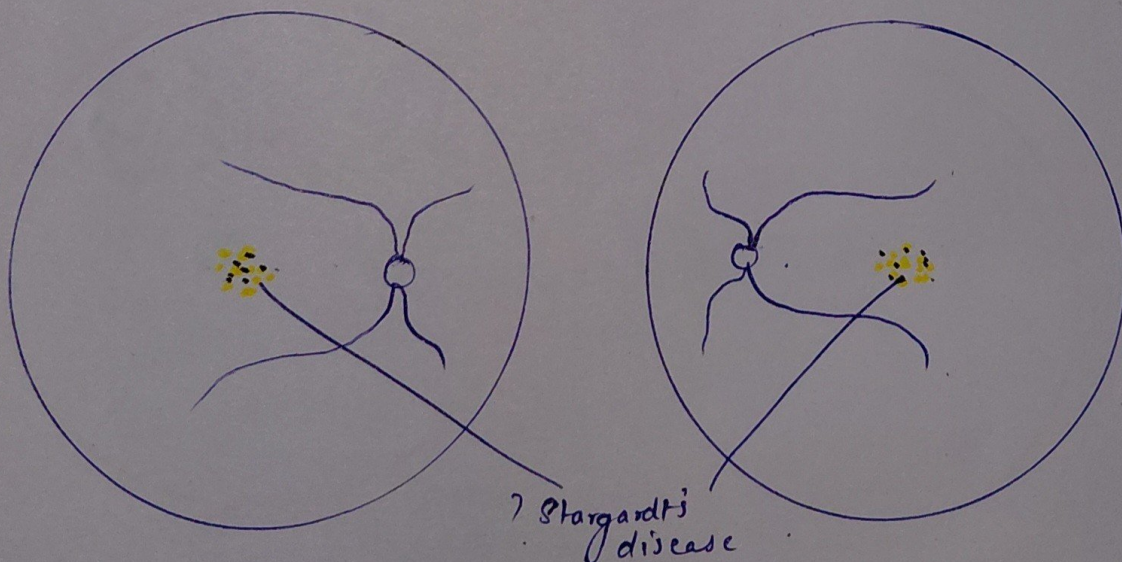

Diagnosis :

(BE) Stargardt's disease

NAME Mrs. SULOCHANA (MANO - 1360290)

AGE / SEX 60y / Female

CHIEF COMPLAINTS RE Defective Vision - 3y

VISION — RE 5/60 CPH 5/60

— LE 6/12 CPH 6/9

NCT — 19
— 18

DM - 11y

CAD - 10y

ANTERIOR SEGMENT

	RE	LE
CONJUNCTIVA	Normal	Normal
CORNEA	Clear	Clear
AC	N	N
IRIS	NCP	NCP
PUPIL	3mm ATL	3mm ATL
LENS	NS - 2	NS - 2

POSTERIOR SEGMENT



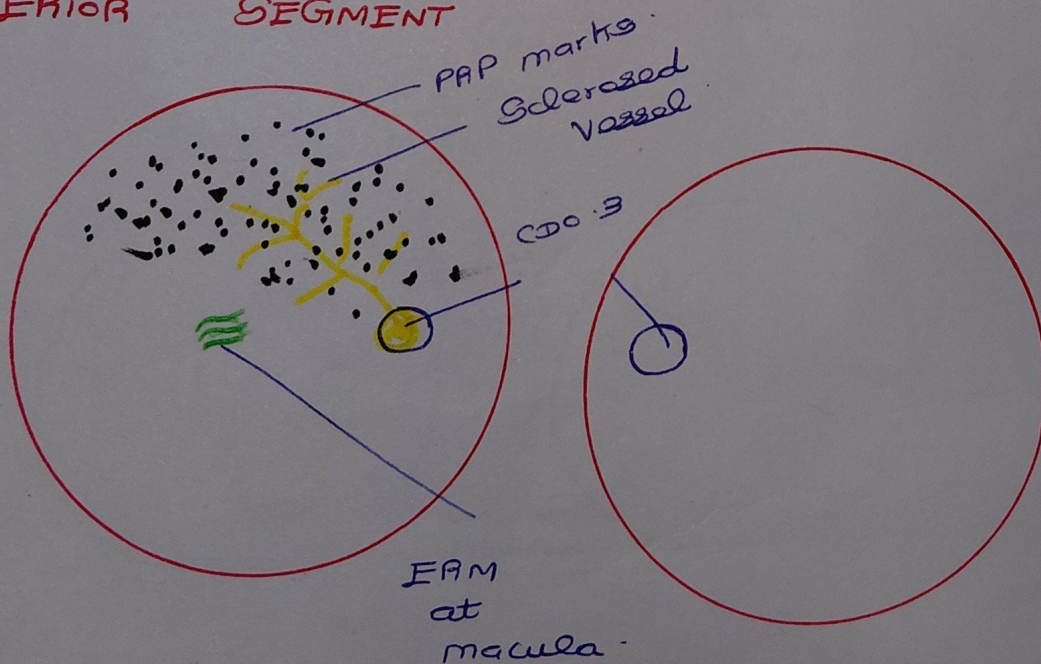

Disc edema /

Pale disc

BE macula OCT

RE - ERM at
macula

LE NAD

DVR — NIPH
— +0.75 D cyl 180°
6/9

N24 — +2.75 N24
NVR — +2.75 N6
N12

DIAGNOSIS

BE Senile
cataract

RE - Retinal vein
occlusion

Name : Mrs Vasanthi (MR : 1182948.)

Age / Sex : 53/F

Chief Complaints : (RE) Defective vision from childhood

Vision :

(RE) : HM+

(LE) : B/36

NCT : < 13
13

CCT : 444
448

Anterior Segment :

	(RE)	(LE)
Pupil	RTL	RTL
Conjunctiva	(N)	(N)
Cornea	Clear	Clear
AC	(N)	(N)
Iris	NCP	NCP
Lens	IMC (NJ-2)	IMC (NJ-2)

Hirschberg : RCS

(RE) Abduction limitation



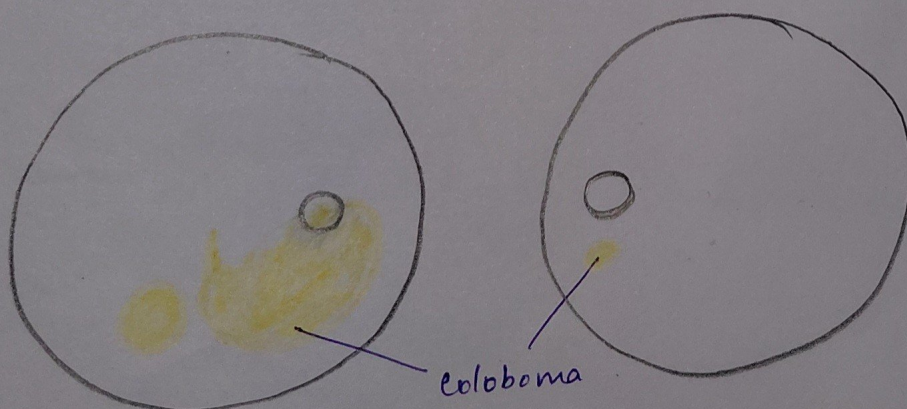

Diagnosis :

choroidal E DISC - RE

LE Retino
choroidal
coloboma

(BE) Coloboma

(BE) Senile Cataract